

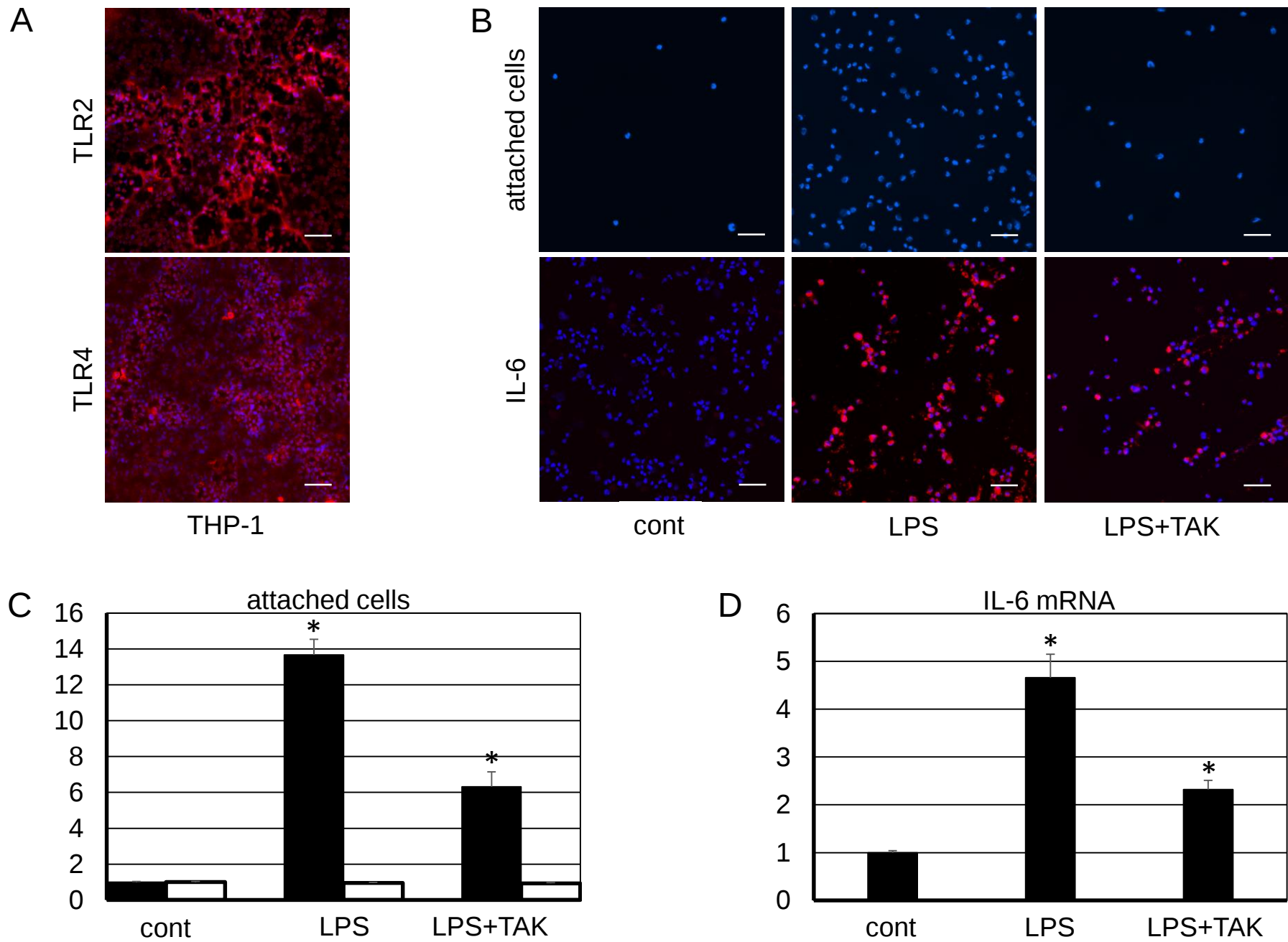
图 1

A

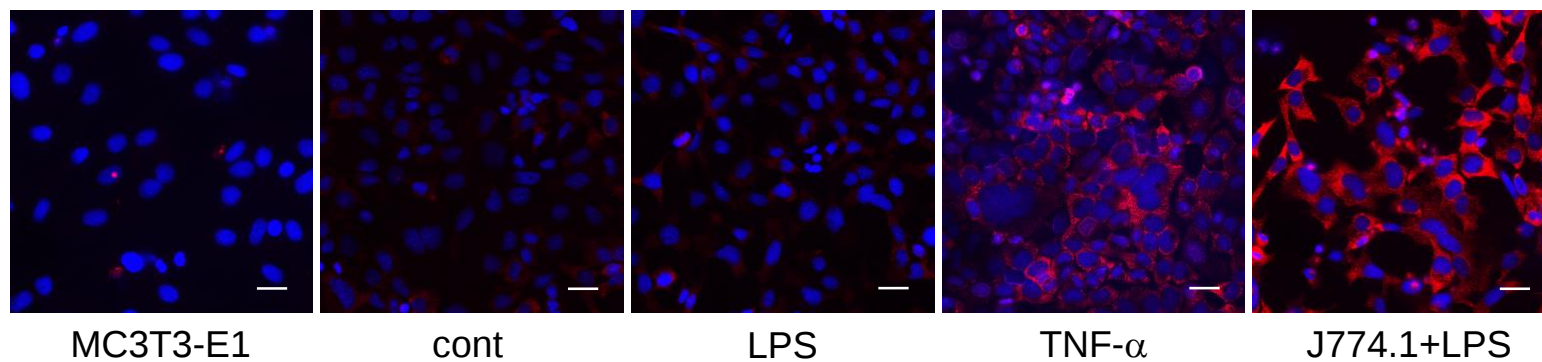

B

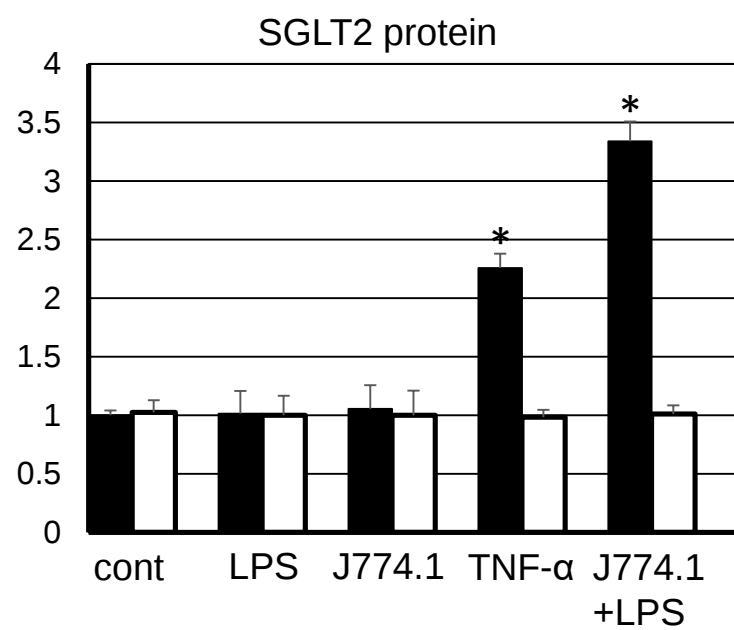

C

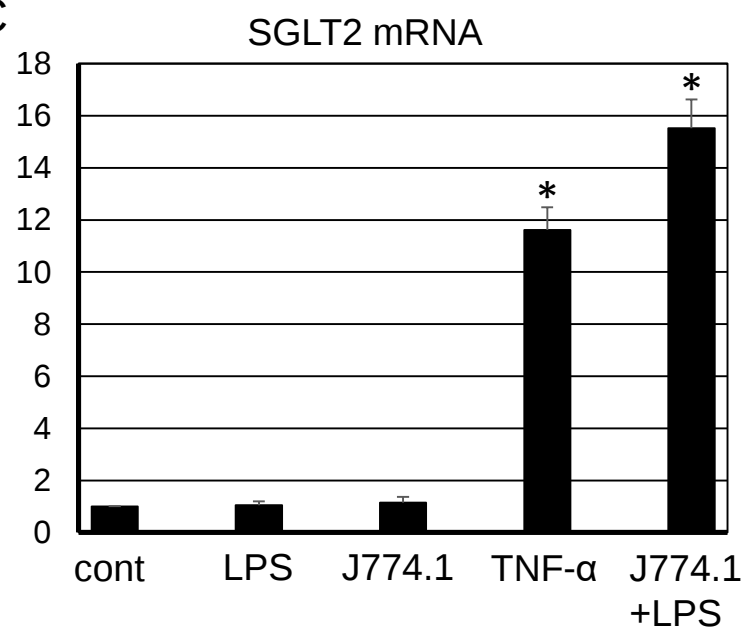

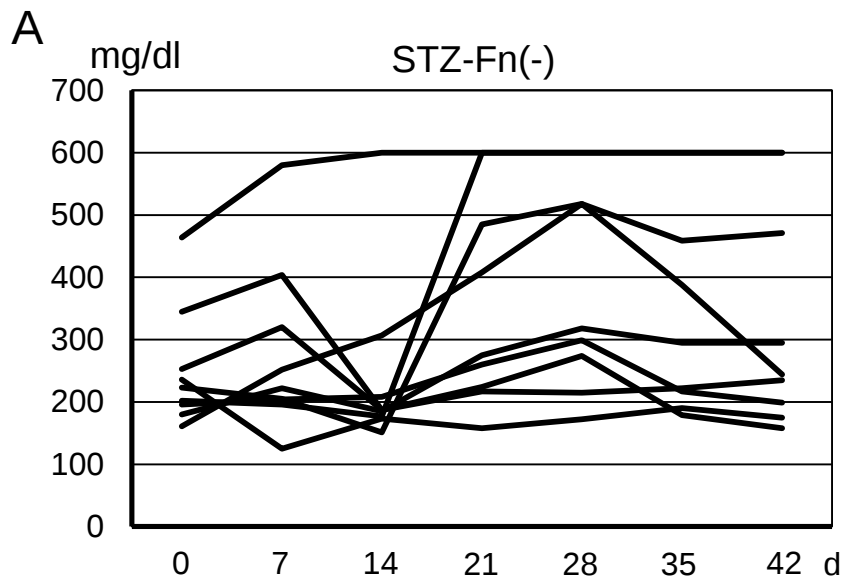

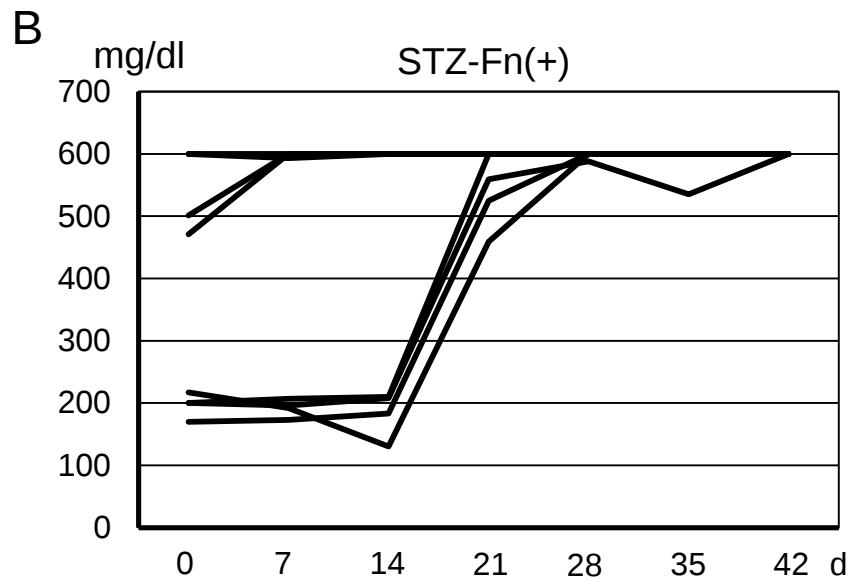

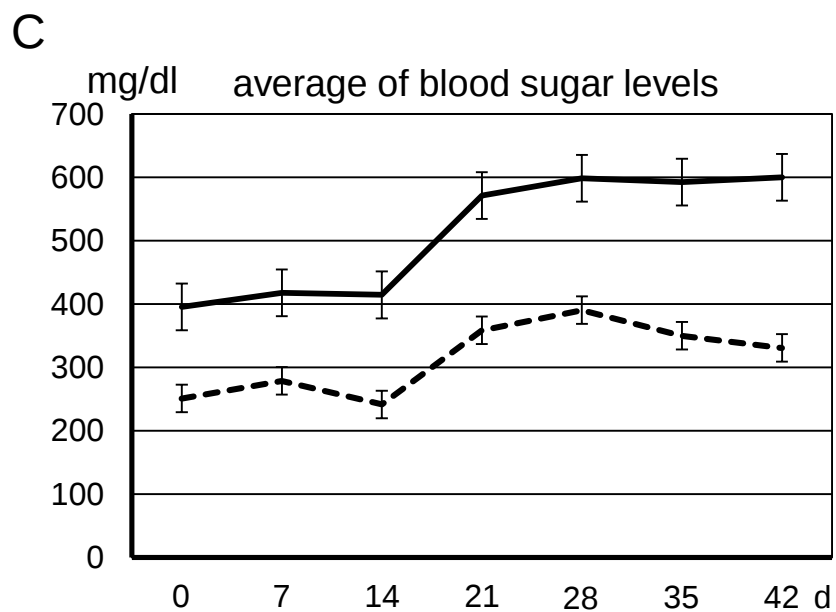

A



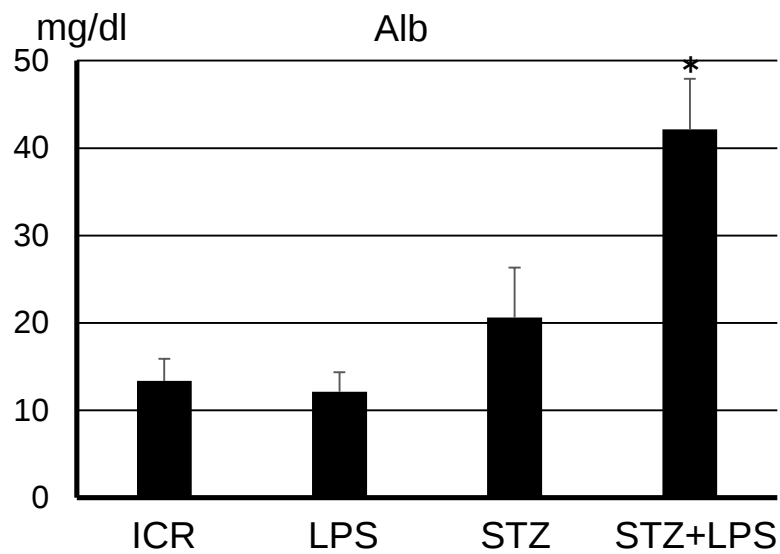

B



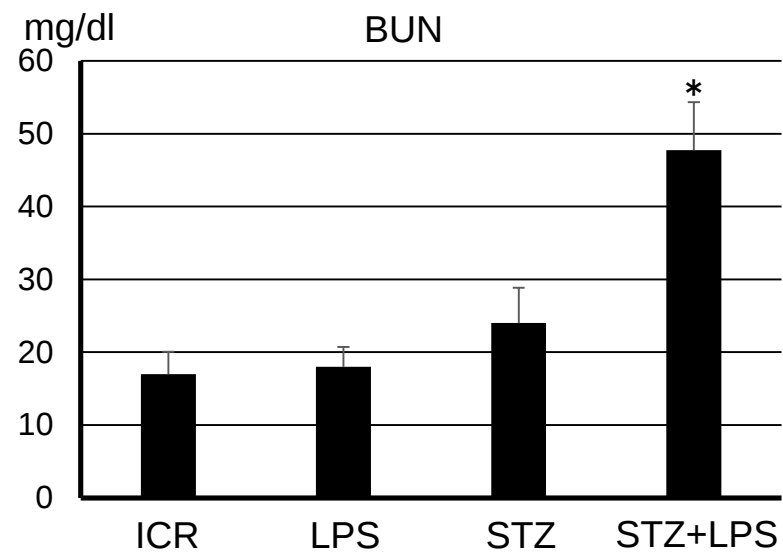

C



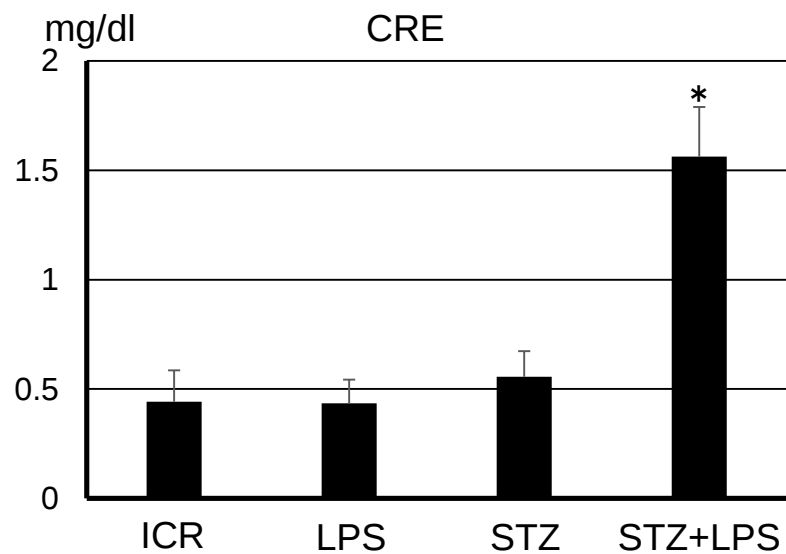

D



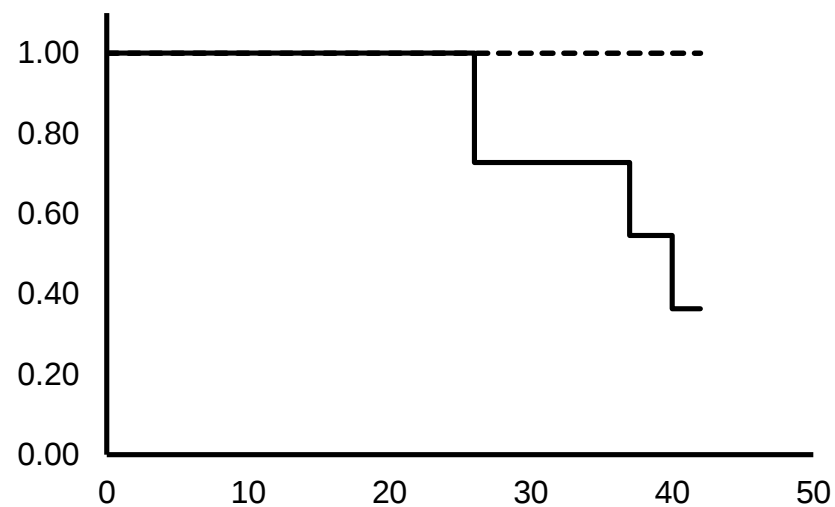

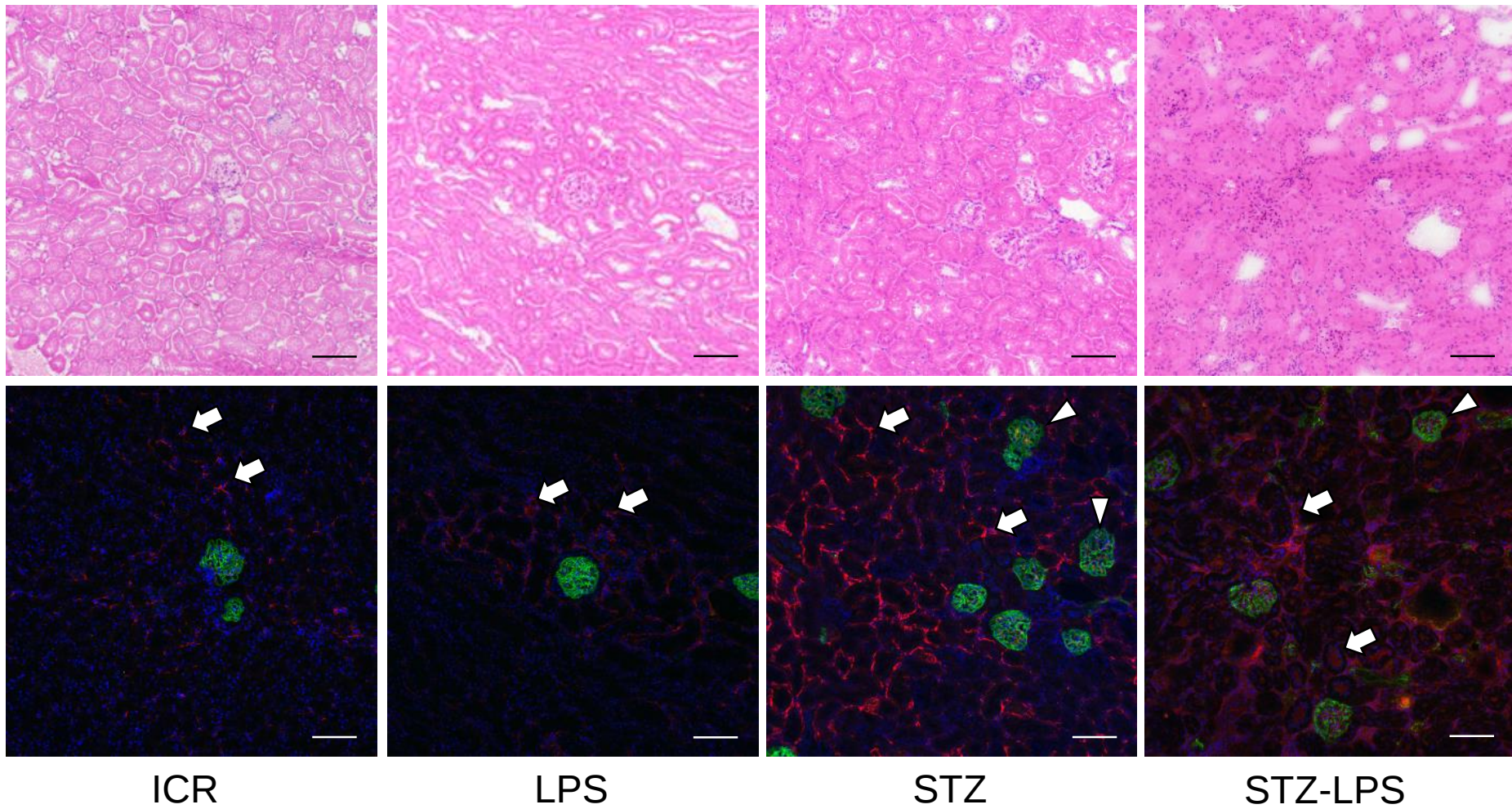

图 5

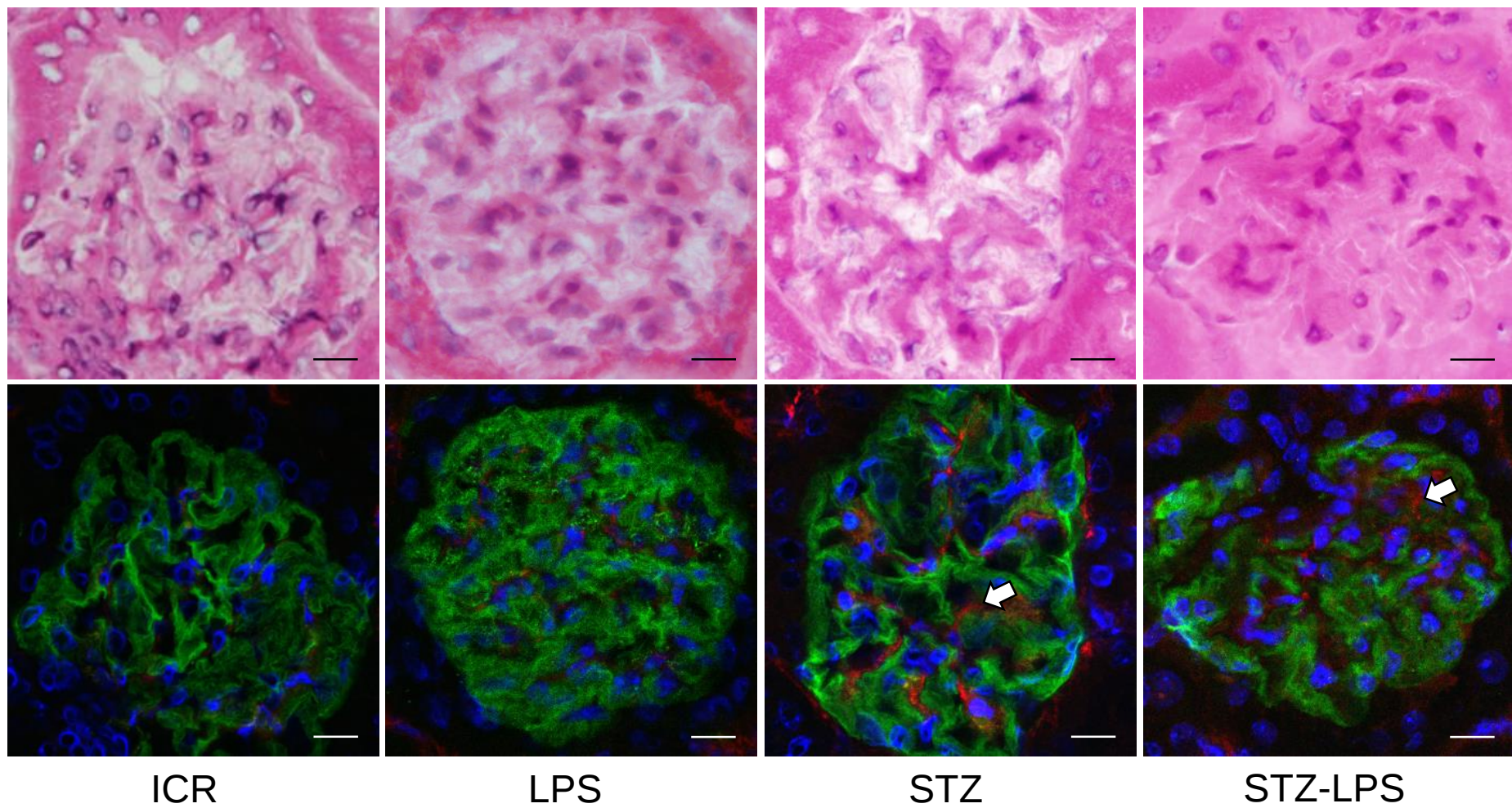

图 6

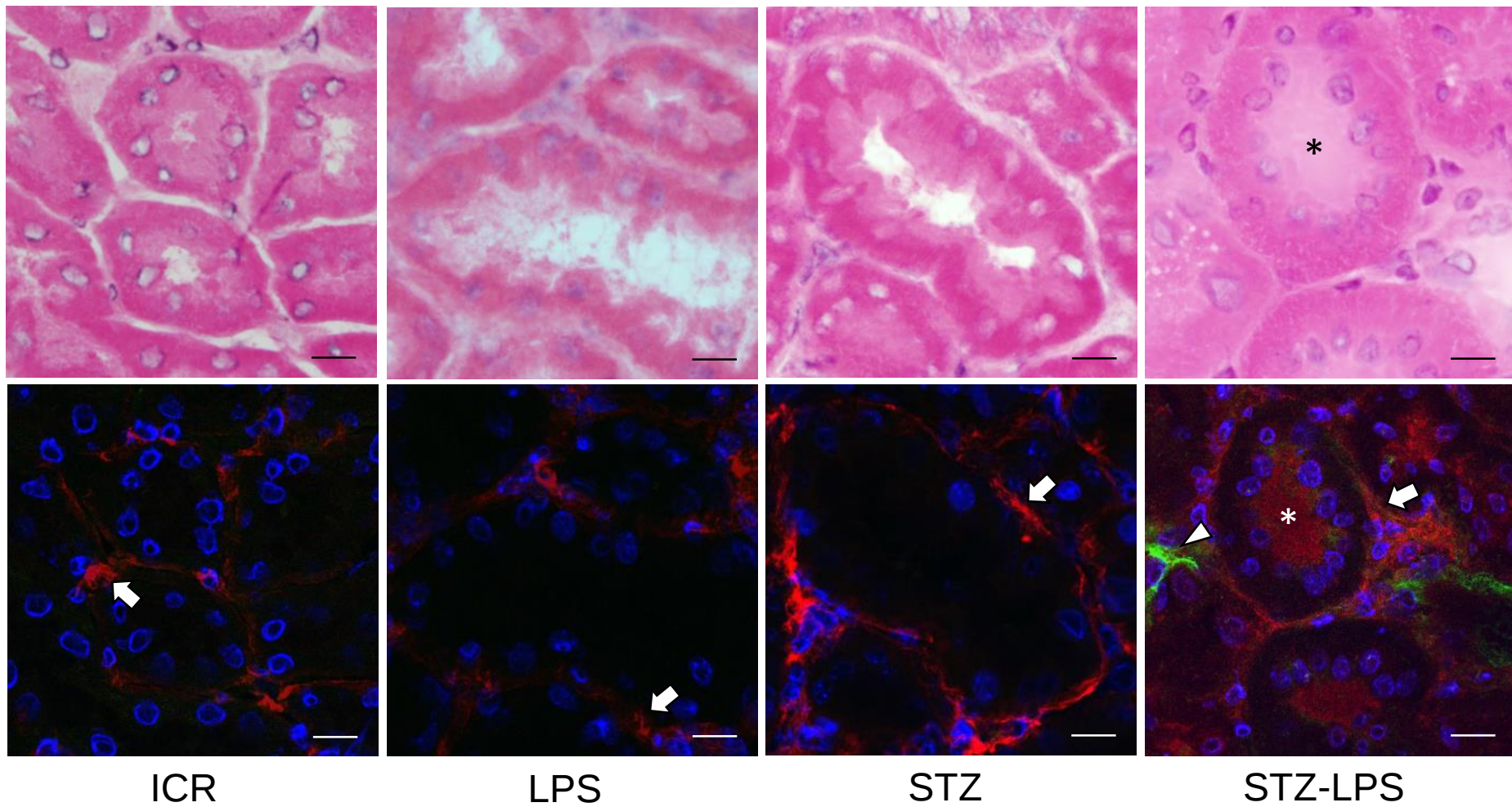

图 7

A



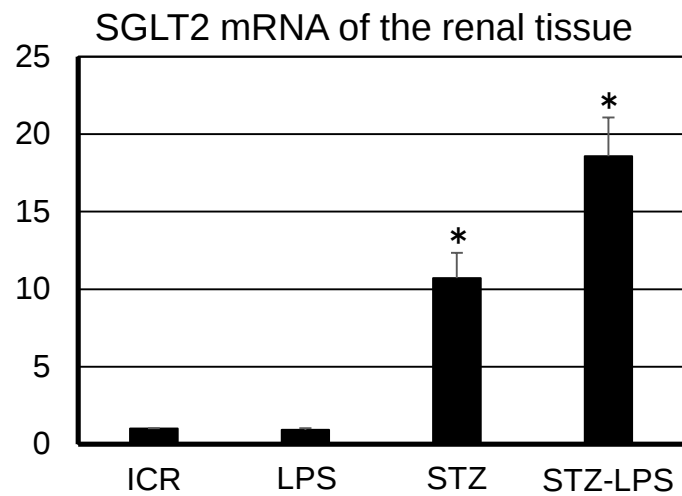

B



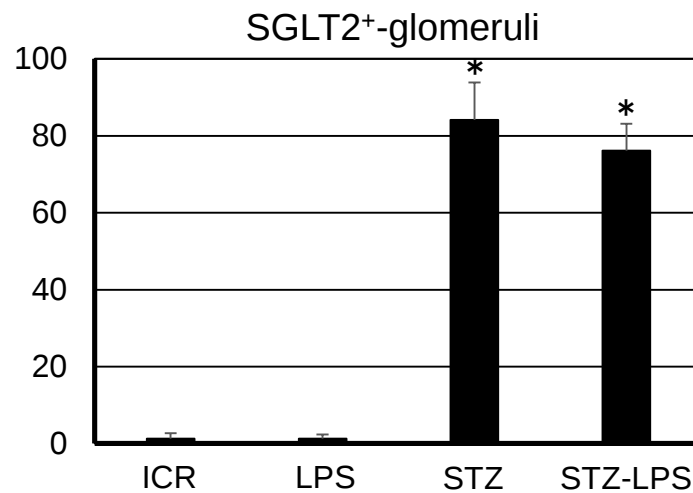

C



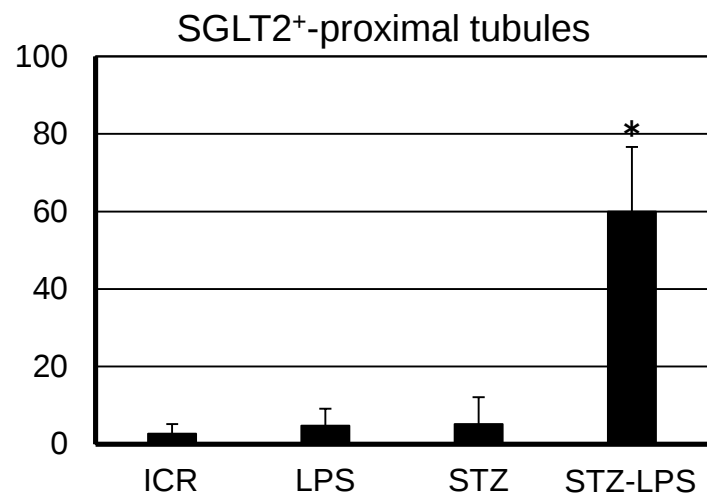

Complex pathogenesis of periodontitis-induced exacerbation of diabetes and nephropathy

