

Figure 1. Magnetic resonance imaging (MRI) findings in the prostate.

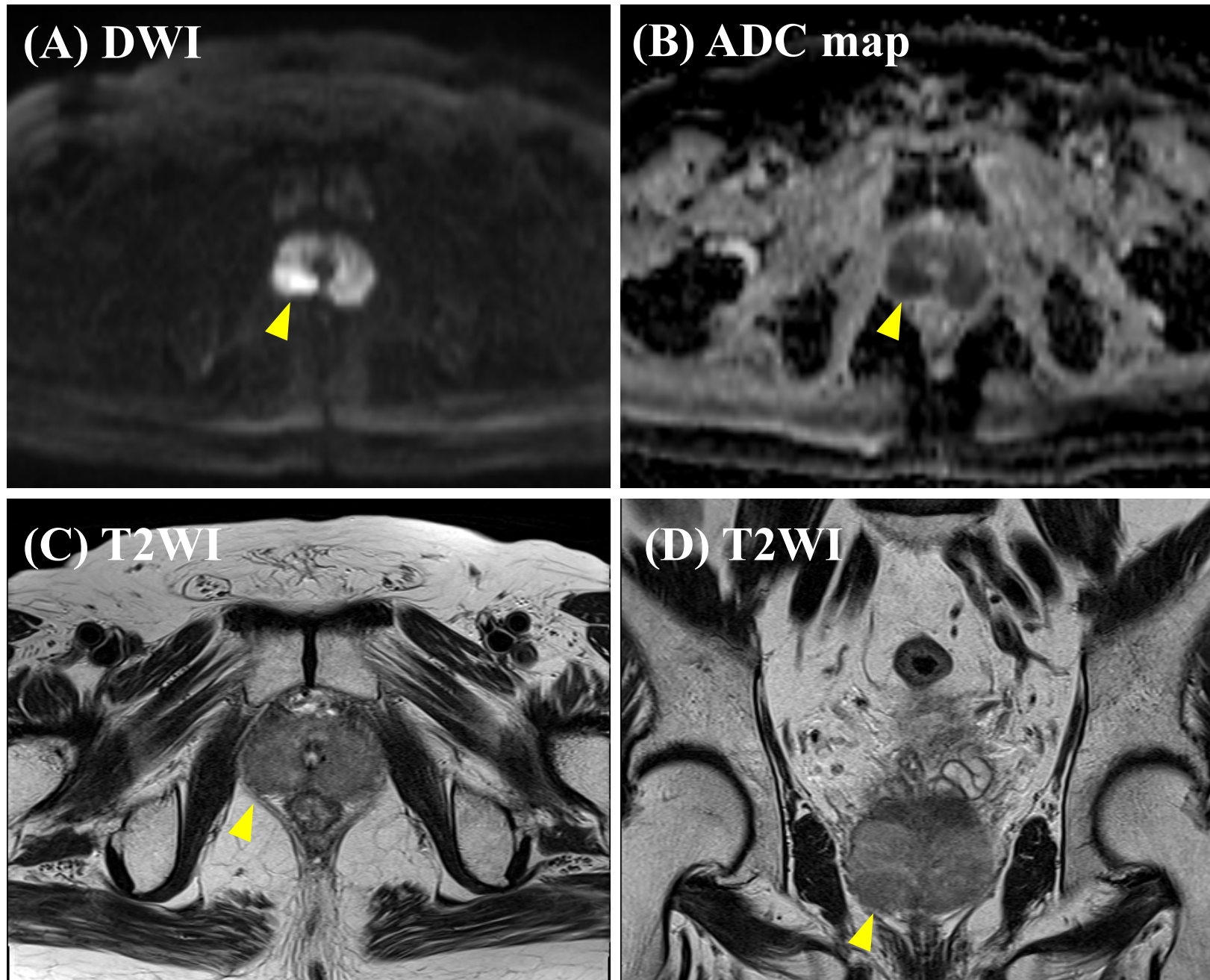

Figure 2. Pathologic findings in prostate biopsy on each staining.

