# **CASE REPORT**

**Open Access** 

# A case of esophageal atresia with the bronchial-like lower esophagus which originates from the left lower lobe bronchus

Terutaka Tanimoto<sup>1\*</sup>, Takuo Noda<sup>1</sup>, Reisuke Imaji<sup>2</sup> and Hiroshi Nouso<sup>1</sup>

# Abstract

**Background:** Esophageal atresia with or without a trachea–esophageal fistula occurs due to the failure of separation or incomplete development of the foregut. Therefore, esophageal atresia is often associated with various forms of tracheobronchial anomalies. We report an extremely rare case of esophageal atresia.

Case presentation: A female infant was born at 37 weeks of gestation and weighed 2596 g. A diagnosis of esophageal atresia and total anomalous pulmonary vein return type III were confirmed. The infant had respiratory distress that required tracheal intubation and ventilatory support soon after birth. Temporary banding of the gastroesophageal junction and gastrostomy were performed on the second day of life. However, her respiratory condition deteriorated due to atelectasis of the left lung and compensatory hyperinflation of the right lung. Preoperative examinations showed the unilobe and atelectatic left lung. The trachea was trifurcated in three directions, and the branch that was expected to be the left main bronchus was blind-ended. The dorsal branch was cartilaginous and bifurcated into the left lower lobe bronchus and lower esophagus approximately 1 cm distal from the tracheal trifurcation. The cartilaginous tissue continued to the lower esophagus. The diagnosis of esophageal atresia with the lower esophagus which originated from the left lower lobe bronchus was made. Esophageal atresia repair was performed when the patient was 4 months of age. The esophagus was dissected distally to the bifurcation of the left lower lobe bronchus via right thoracotomy. The lower esophagus was bronchial-like in appearance, transitioning to the normal esophageal wall approximately 7 mm distal to the transected edge. The cartilage tissue was completely resected during surgery, and a primary end-to-end anastomosis of the esophagus was successfully performed. Histopathological findings revealed that the extracted specimen was surrounded by tracheal cartilage and that the inner surface was covered by stratified squamous epithelium that originated from the esophagus.

**Conclusions:** In cases of esophageal atresia with an atypical clinical presentation, there may be unique structural abnormalities of the foregut. We emphasize the importance of a preoperative surgical planning since an inadequate operation can lead to fatal complications.

**Keywords:** Esophageal atresia, Communicating bronchopulmonary foregut malformation, Broncho-esophageal fistula

\*Correspondence: tktanimoto@gmail.com

<sup>1</sup> Department of Pediatric Surgery, Okayama University Hospital, 2-5-1 Shikatacho, Kita-ku, Okayama, Okayama 700-8558, Japan Full list of author information is available at the end of the article

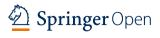

# Background

Esophageal atresia (EA) with or without a trachea– esophageal fistula (TEF) occurs due to the failure of separation or incomplete development of the foregut [1]. Therefore, EA is often associated with various forms of tracheobronchial anomalies. We present an extremely rare case of EA in which the lower esophagus originated

© The Author(s) 2022. **Open Access** This article is licensed under a Creative Commons Attribution 4.0 International License, which permits use, sharing, adaptation, distribution and reproduction in any medium or format, as long as you give appropriate credit to the original author(s) and the source, provide a link to the Creative Commons licence, and indicate if changes were made. The images or other third party material in this article are included in the article's Creative Commons licence, unless indicated otherwise in a credit line to the material. If material is not included in the article's Creative Commons licence and your intended use is not permitted by statutory regulation or exceeds the permitted use, you will need to obtain permission directly from the copyright holder. To view a copy of this licence, visit http://creativecommons.org/licenses/by/4.0/.



from the left lower lobe bronchus and transitioned from the bronchial tissue to esophageal tissue.

#### **Case presentation**

A female infant was born at 37 weeks of gestation and weighed 2596 g. A diagnosis of EA and total anomalous pulmonary vein return type III (TAPVR type III) were confirmed by chest radiography and ultrasonography, respectively (Fig. 1). The infant had respiratory distress that required tracheal intubation and ventilatory support soon after birth. Temporary banding of the

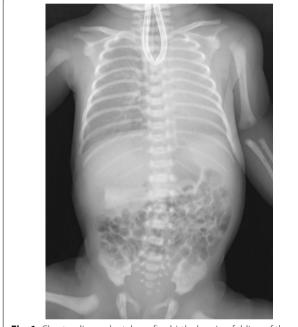

**Fig. 1** Chest radiography taken after birth showing folding of the nasogastric tube in the upper pouch and hypoplasia of the left lung

gastroesophageal junction and gastrostomy were performed on the second day of life. However, her respiratory condition deteriorated due to atelectasis of the left lung and compensatory hyperinflation of the right lung. Because of this atypical clinical course, she was transferred to our hospital.

Contrast-enhanced computed tomography (CT) showed an atelectatic unilobe in the left lung. The trachea was trifurcated in three directions. The morphology of the right main bronchus was normal, and the branch that was expected to be the left main bronchus was blind-ended. The dorsal branch was bifurcated into the left lower lobe bronchus and lower esophagus approximately 1 cm distal from the tracheal trifurcation (Fig. 2). Based on these findings, communicating bronchopulmonary foregut malformation (cBPFM) Group IA, an EA combined with an affected lung bronchus originating from the lower esophagus, was suspected.

In cases of cBPFM Group IA, the esophagus proximal to the bifurcation of the left lower lobe bronchus would be presumed to be easily collapsed without positive pressure ventilation. However, the tracheobronchoscopy examination revealed that the dorsal branch was cartilaginous, and the lumen's shape was retained without positive pressure (Fig. 3). Furthermore, cartilage tissue was also observed in the lower esophagus, presenting a bronchial-like appearance that transitioned to a normal esophageal wall in the middle of the lower esophagus. These findings suggested that this was not a case of cBPFM Group IA, but was instead type C EA where the lower esophagus originated from the left lower lobe bronchus. This meant that air entering into the left lower lobe would be maintained after the dissection of the esophagus distal to this bifurcation. We performed TAPVR repair when the patient was

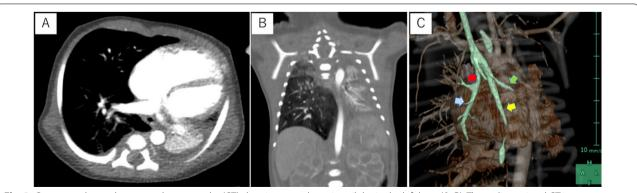

**Fig. 2** Contrast-enhanced computed tomography (CT) showing an atelectatic unilobe in the left lung (**A**, **B**). Three-dimensional CT image representing the tracheal trifurcation in three directions; the right main bronchus (blue arrow), blind-ended branch considered to be the left main bronchus (red arrow), and dorsal branch bifurcated to left lower lobe bronchus (green arrow) and the lower esophagus (yellow) (**C**)

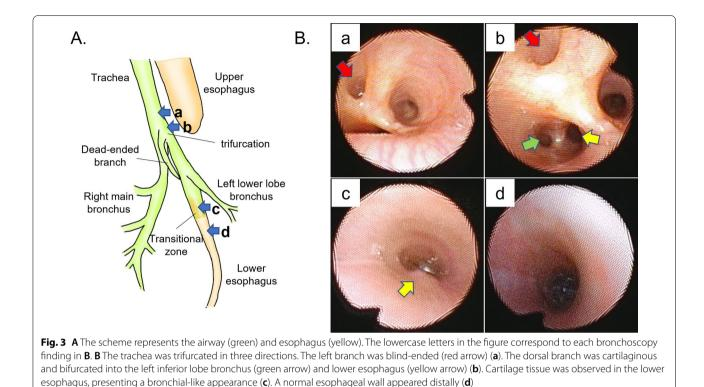

3 months of age and planned the EA repair when the patient was 4 months of age.

Right thoracotomy with a transpleural approach was applied to minimize the compression of the right lung. After carefully defining the bifurcation of the left lower lobe bronchus and lower esophagus by bronchoscope observation, the esophagus was dissected a few millimeters distal to the bifurcation. The lower esophagus was bronchial-like in appearance, transitioning to the normal esophageal wall approximately 7 mm distal to the transected edge. To avoid postoperative complications of esophageal stricture, the cartilaginous esophagus was completely removed. Approximately 10 mm of the lower esophagus was resected, resulting in a larger distance between the upper and lower esophagus than predicted. By performing Livaditis myotomy, the esophagus could be primarily anastomosed.

Postoperatively, the left lung was well aerated, and the baby was extubated on postoperative day 5. Anastomotic stricture, possibly due to postoperative scarring, required 2 dilatations, however, the passage of food then became satisfactory (Fig. 4). Histopathological findings revealed that the resected specimen was surrounded by tracheal cartilage, and the mucosa layer included a stratified squamous epithelium that originated from the esophagus (Fig. 5). These findings

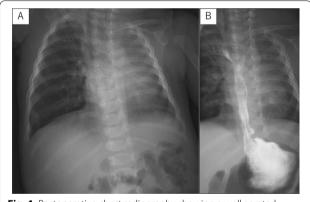

**Fig. 4** Postoperative chest radiography showing a well aerated left lung (**A**). Esophagography showing satisfactory passage at the anastomotic site (**B**)

demonstrated that this specimen included the transitional area from the bronchus to the esophagus.

## Discussion

The etiology of EA with or without TEF is reported to occur due to the failure of separation or incomplete development of the foregut. Therefore, EA is often comorbid with various forms of tracheobronchial anomalies [2]. cBPFM, one of these malformations, is defined

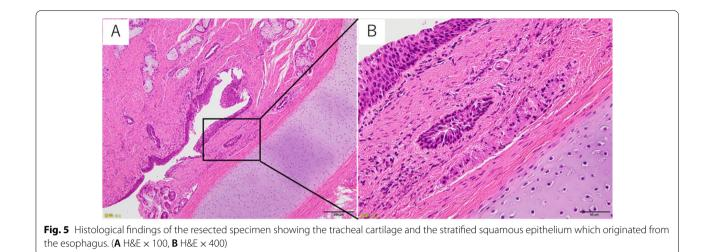

by a patent congenital communication between the esophagus or stomach and an isolated portion of the respiratory tract [3]. Srikanth et al. [4] classified cBPFM into four groups. Among these, group IA is associated with EA/TEF and the entire lung arises from the lower esophagus or stomach. The corresponding mainstem bronchus is absent from the trachea.

cBPFM has diagnostic difficulties [5], and in our case, the challenge was to differentiate between a diagnosis of cBPFM type IA and an atypical case of type C EA. In general, a case of type C EA has the entry site of the lower esophagus located around the tracheal bifurcation, in which case the esophagus would need to be dissected at this site and an end-to-end esophageal anastomosis is performed. In the case of cBPFM group IA, although the lower esophagus needs to be dissected and anastomosed at the same site as in type C EA, tracheobronchial anastomosis [6] or lobectomy [7] of the esophageal-originating lung is additionally needed. Our case was different from both cases. In our patient, the malformation formed as a type C EA with an additional characteristic that the bronchial-like lumen was observed from tracheal trifurcation to the lower esophagus. Therefore, it was necessary to dissect the lower esophagus distal to this bifurcation and to resect the bronchial-like portion of the lower esophagus. In each of these cases, the surgical procedures are completely different, and inadequate operations can cause fatal complications. A preoperative surgical planning is crucial in cases of EA with an atypical clinical course.

Regarding the diagnosis of this case, there is an alternative explanation. We diagnosed this case as esophageal atresia with the bronchial-like lower esophagus which originates from the left lower lobe bronchus. However, this case could also be considered as a case of cBPFM Group IA with bronchial-like lower esophagus. The main difference between these diagnoses is whether the dorsal branch of tracheal trifurcation is considered as a left lower lobe bronchus or a bronchial-like lower esophagus. Since they present similar morphologies, it is difficult to distinguish between them. This is the first case report of this kind of malformation, making it difficult to classify this case.

The left lung was unilobed, and a left-sided approach with right one-lung ventilation was considered. However, the patient had a usual left-sided aortic arch; hence, a left-sided approach was expected to have a higher risk of intraoperative organ injury and postoperative esophageal obstruction due to flexion. This logic is similar to a case, in which the patient had an EA with a right-sided aortic arch that was treated surgically by a right-sided approach [8, 9]. Therefore, we selected a right-sided approach. Furthermore, a transpleural approach was applied to minimize the compression of the right lung. This was because the thoracoscopic approaches would compress the entire right lung, resulting in intraoperative respiratory distress. In addition, we thought it would be safer to compress the lung under direct observation by transpleural approach rather than by extrapleural approach.

The transected edge of the esophagus contained cartilage around two-thirds of its circumference, presenting as a bronchial-like appearance. It has been reported that small islands of cartilage are present within the lower esophageal wall in some cases of EA [10]. However, there have been no previous reports in which the lower esophagus showed a bronchial-like appearance and transitioned into the esophagus. This case is extremely uncommon among the types of tracheoesophageal malformations. In these types of cases, we recommend complete resection of the bronchial-like tissue at surgery. The remnant of the esophagus wall would certainly cause the same situation as congenital esophageal stenosis [11]. Extensive resection of the lower esophagus can make primary repair of EA/TEF challenging and conversion of the surgical procedure should be taken into consideration.

## Conclusions

We experienced a case of EA that required differential diagnosis from cBPFM type IA. In cases of EA with an atypical clinical presentation, there may be unique structural abnormalities of the foregut. We emphasize the importance of a preoperative surgical planning in EA since an inadequate preoperative diagnosis can lead to fatal complications.

#### Abbreviations

EA: Esophageal atresia; TEF: Tracheoesophageal fistula; TAPVR: Total anomalous pulmonary vein return.

#### Acknowledgements

I would like to thank American Journal Experts (AJE) and Jonathan Bateman for editing my English.

#### Author contributions

TT: data collection, writing the paper. TN: study concept. RI and HN: collaborated in the patient's medical care. All authors read and approved the final manuscript.

#### Funding

This report did not receive any specific grant from funding agencies in the public, commercial, or not-for-profit sectors.

#### Availability of data and materials

The dataset supporting the conclusion of this article is included within the article.

#### Declarations

#### Ethics approval and consent to participate

Not applicable.

#### Consent for publication

Consent was obtained from the patient's parents for publication of this case report and accompanying images.

#### **Competing interests**

The authors declare that there are no competing interests regarding the publication of this paper.

#### Author details

<sup>1</sup>Department of Pediatric Surgery, Okayama University Hospital, 2-5-1 Shikatacho, Kita-ku, Okayama, Okayama 700-8558, Japan. <sup>2</sup>Department of Pediatric Surgery, Hiroshima City Hiroshima Citizens Hospital, 7-33 Motomachi, Naka-ku, Hiroshima, Hiroshima 730-8518, Japan.

#### Received: 3 June 2022 Accepted: 10 August 2022 Published online: 15 August 2022

#### References

 Perin S, McCann CJ, Borrelli O, De Coppi P, Thapar N. Update on foregut molecular embryology and role of regenerative medicine therapies. Front Pediatr. 2017;5:91.

- Brosens E, Ploeg M, van Bever Y, Koopmans AE, IJsselstijin H, Rottier RJ, et al. Clinical and etiological heterogeneity in patients with tracheoesophageal malformations and associated anomalies. Eur J Med Genet. 2014;57:440–52.
- Gerle RD, Jaretzki A 3rd, Ashley CA, Berne AS. Congenital bronchopulmonary-foregut malformation. Pulmonary sequestration communicating with the gastrointestinal tract. N Engl J Med. 1968;278:1413–9.
- Srikanth MS, Ford EG, Stanley P, Mahour GH. Communicating bronchopulmonary foregut malformations: classification and embryogenesis. J Pediatr Surg. 1992;27:732–6.
- Boersma D, Koot BG, van der Griendt EJ, van Rijn RR, van der Steeg AF. Congenital bronchopulmonary foregut malformation initially diagnosed as esophageal atresia type C: challenging diagnosis and treatment. J Pediatr Surg. 2012;47:e59-62.
- Michel JL, Revillon Y, Salakos C, De Blic J, Jan D, Beringer A, et al. Successful bronchotracheal reconstruction in esophageal bronchus: two case reports. J Pediatr Surg. 1997;32:739–42.
- Leithiser RE Jr, Capitanio MA, Macpherson RI, Wood BP. "Communicating" bronchopulmonary foregut malformations. AJR Am J Roentgenol. 1986;146:227–31.
- Mentessidou A, Avgerinos I, Avgerinos N, Skandalakis PN, Mirilas P. Right or left thoracotomy for esophageal atresia and right aortic arch? Systematic review and surgicoanatomic justification. J Pediatr Surg. 2018;53:2128–35.
- Tanimoto T, Noda T, Nouso H, Miyata Y. A case of esophageal atresia complicated by a right-sided aortic arch with right ductus arteriosus and inferior vena cava interruption with hemiazygos continuation. J Pediatr Surg Case Rep. 2022;77: 102167.
- Dutta HK, Mathur M, Bhatnagar V. A histopathological study of esophageal atresia and tracheoesophageal fistula. J Pediatr Surg. 2000;35:438–41.
- 11. Zhao LL, Hsieh WS, Hsu WM. Congenital esophageal stenosis owing to ectopic tracheobronchial remnants. J Pediatr Surg. 2004;39:1183–7.

#### Publisher's Note

Springer Nature remains neutral with regard to jurisdictional claims in published maps and institutional affiliations.

# Submit your manuscript to a SpringerOpen<sup>®</sup> journal and benefit from:

- Convenient online submission
- ► Rigorous peer review
- Open access: articles freely available online
- High visibility within the field
- Retaining the copyright to your article

Submit your next manuscript at > springeropen.com