#### CLINICAL IMAGE



# Vision loss, tractional retinal detachment, and profound anemia due to rectal carcinoma

Akira Yamamoto<sup>1</sup> | Yoshito Nishimura<sup>1</sup> | Mikako Obika<sup>1</sup> | Yuki Morizane<sup>2</sup> | Fumio Otsuka<sup>1</sup>

#### Correspondence

1304

Akira Yamamoto, Department of General Medicine, Okayama University Graduate School of Medicine, Dentistry and Pharmaceutical Sciences, 2-5-1 Shikatacho, Kita-ku, Okayama 700-8558, Japan. Email: ymtakira@gmail.com

#### Abstract

Profound anemia can cause severe proliferative retinopathy and tractional retinal detachment; therefore, it is important to closely investigate the cause of anemia. Endoscopy and computed tomography are valuable tools for this purpose.

#### KEYWORDS

anemia, anemic retinopathy, rectal cancer, retinal detachment

A 39-year-old woman without a medical history of diabetes mellitus had a complaint of bilateral visual loss lasting three months. The patient compulsively consumed ice for a period of 2 years due to an eating disorder called pica. Furthermore, she had noticed the presence of heart palpitations for the prior 6 months. Physical examination revealed that her conjunctiva was severely anemic, and laboratory data showed markedly low hemoglobin (3.5 g/dL). Fundoscopy revealed multiple retinal and preretinal hemorrhages and proliferative membranes (Figure 1A), while optical tomography (Figure 1B) showed tractional retinal detachment in the left eye. In the process of further examination of the anemia, advanced rectal cancer

with a hemorrhagic source was revealed by whole-body computed tomography (Figure 1C) and colonoscopy (Figure 1D).

Anemic retinopathy has been considered to be caused by retinal hypoxia, leading to endothelial injury and retinal neovascularization. Proliferative membranes causing tractional retinal detachment can be seen in advanced cases. The risk for occurrence of anemic retinopathy is increased in patients with lowered hemoglobin of 8 g/dL. Typical fundus findings of anemic retinopathy include retinal hemorrhages, exudates, and papilledema. Attention should be paid to the possible complication of retinopathy in cases of progressive anemia with visual disturbance.

This is an open access article under the terms of the Creative Commons Attribution NonCommercial License, which permits use, distribution and reproduction in any medium, provided the original work is properly cited and is not used for commercial purposes.

© 2020 The Authors. Clinical Case Reports published by John Wiley & Sons Ltd.

wileyonlinelibrary.com/journal/ccr3 Clin Case Rep. 2020;8:1304–1305.

<sup>&</sup>lt;sup>1</sup>Department of General Medicine, Okayama University Graduate School of Medicine, Dentistry and Pharmaceutical Sciences, Okayama, Japan

<sup>&</sup>lt;sup>2</sup>Department of Ophthalmology, Okayama University Graduate School of Medicine, Dentistry and Pharmaceutical Sciences, Okayama, Japan

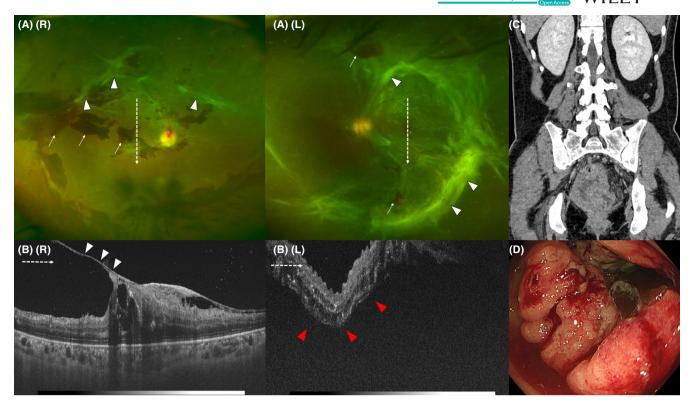

**FIGURE 1** Fundoscopy (A) and optical coherence tomography scan images (vertical scan) of the macula (B) demonstrate multiple retinal and preretinal hemorrhages (white arrows), proliferative membranes (white arrowheads), and tractional retinal detachment (red arrowheads). The dotted arrows indicate the location corresponding to the section of the optical coherence tomography image. Computed tomography (C) and colonoscopy (D) showed advanced rectal cancer with a hemorrhagic source

## CONFLICT OF INTEREST

The authors declare no conflicts of interest in association with the present study.

## **AUTHOR CONTRIBUTION**

AY: involved in writing the manuscript. YN and MO: involved in editing of the manuscript. YM: involved in the ophthalmological examination and editing of the manuscript. FO: involved in supervision of all procedures.

# ORCID

Akira Yamamoto https://orcid.org/0000-0001-7574-6446
Yoshito Nishimura https://orcid.
org/0000-0003-0224-7501

Fumio Otsuka https://orcid.org/0000-0001-7014-9095

#### REFERENCES

- Mansour A, Lee J, Yahng S, et al. Ocular manifestations of idiopathic aplastic anemia: retrospective study and literature review. *Clin Ophthalmol*. 2014;8:777-787.
- Carraro MC, Rossetti L, Gerli GC. Prevalence of retinopathy in patients with anemia or thrombocytopenia. Eur J Haematol. 2001;67:238-244.

How to cite this article: Yamamoto A, Nishimura Y, Obika M, Morizane Y, Otsuka F. Vision loss, tractional retinal detachment, and profound anemia due to rectal carcinoma. *Clin Case Rep.* 2020;8:1304–1305. https://doi.org/10.1002/ccr3.2833