Figure 1

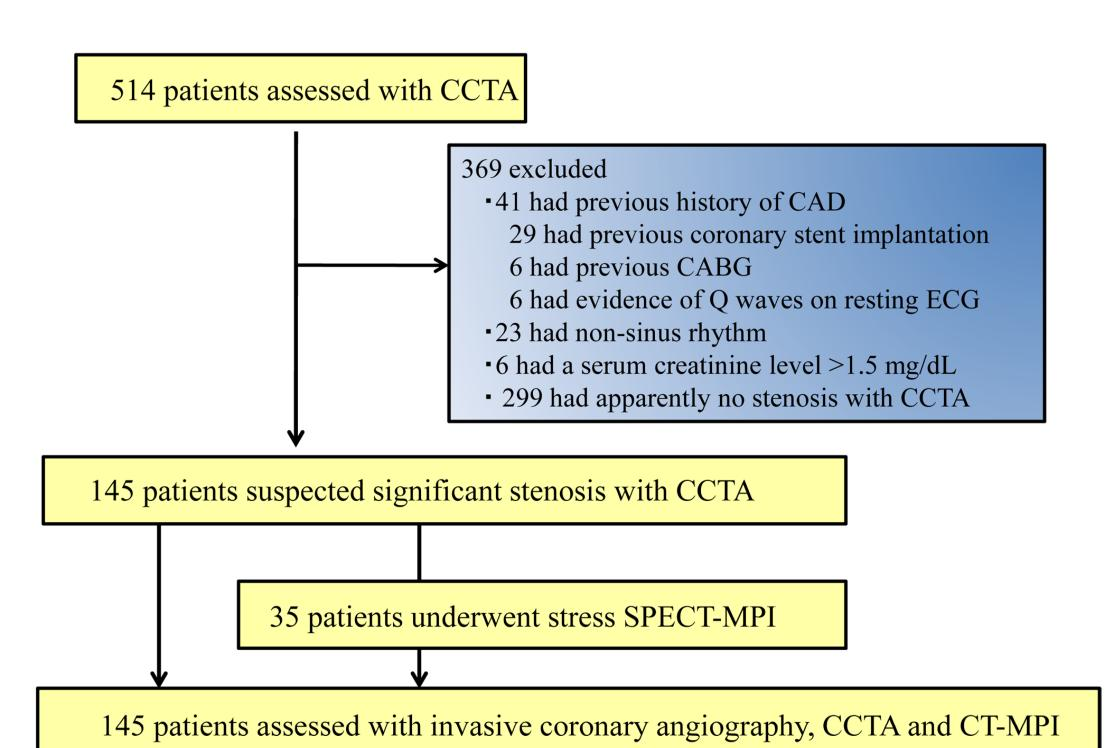

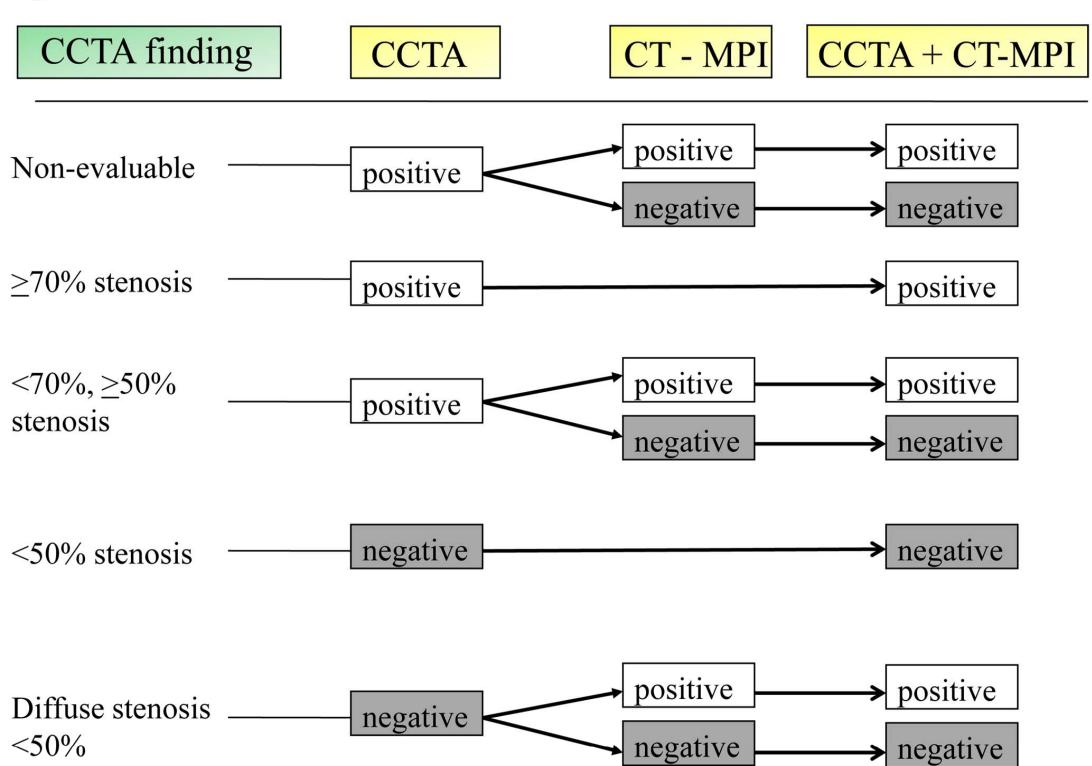

gure 3 ) cctA

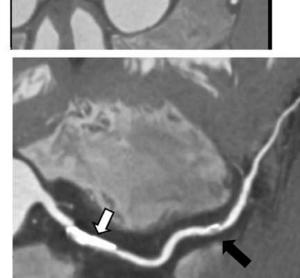

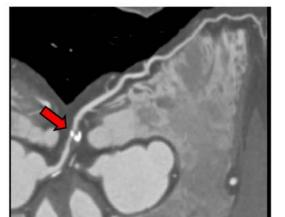

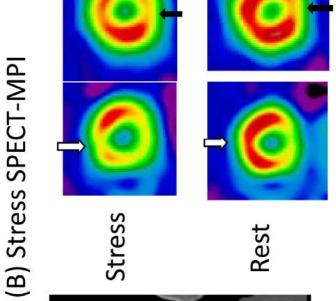

(D) Invasive Angiography

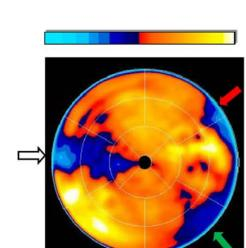

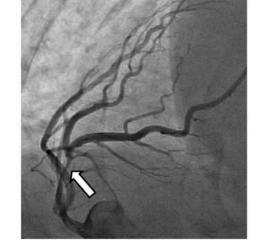

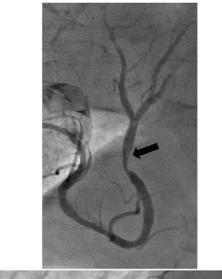

:) Short-axis and long-axis CT images

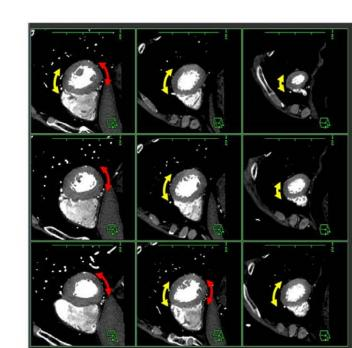

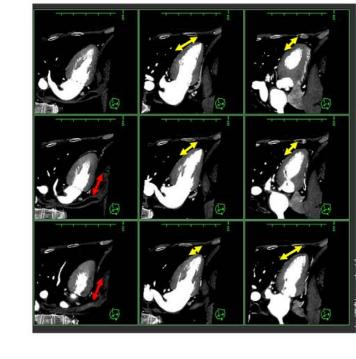

(A) CCTA igure 4

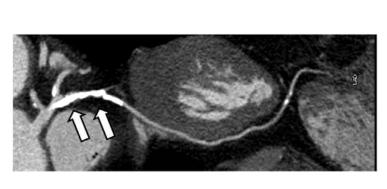

(B) SPECT MPI Stress

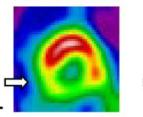

Rest





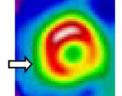

(D) Invasive Angiography





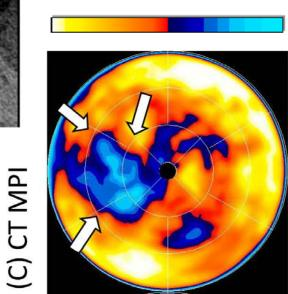

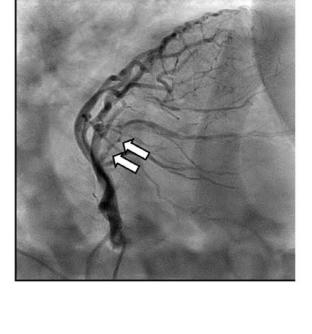

(E) Short-axis and long-axis CT images

